KIDNEY ATLAS

SUBJECT

NAME

YEAR · SEMESTER

School of MedTech

ORGAN

SYSTEM

DATE

POSITION & RELATIONS

COVERINGS · CAPSULE, FAT, RENAL FASCIA

HILUM · ORDER OF STRUCTURES

INTERNAL STRUCTURE · CORTEX, MEDULLA, CALYCES

BLOOD SUPPLY · RENAL ARTERY TO SEGMENTS

VENOUS DRAINAGE

NERVE SUPPLY

LYMPH DRAINAGE

NEPHRON & FUNCTION · DRAW IT

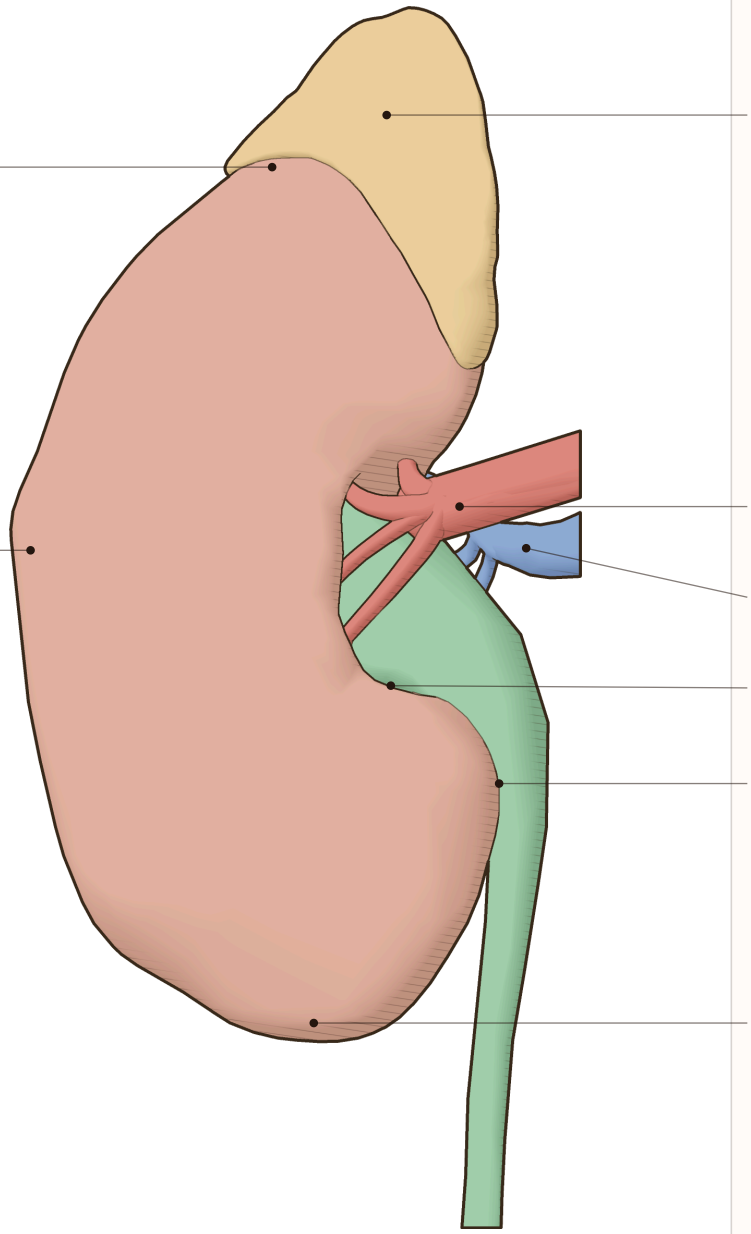
CLINICAL LINKS · WHAT GOES WRONG

RECALL CHECK ☐ Day 1 ☐ Day 3 ☐ Day 7 ☐ Day 21

ORGAN _____ VIEW _____ DATE _____

1 _____

2 _____



3 _____

4 _____

5 _____

6 _____

7 _____

8 _____

RIGHT KIDNEY · ANTERIOR

NOTES · RELATIONS, BLOOD SUPPLY, CLINICAL

BLURT IT

RECALL CHECK ☐ Day 1 ☐ Day 3 ☐ Day 7 ☐ Day 21

ORGAN _____ VIEW _____ DATE _____

1 _____

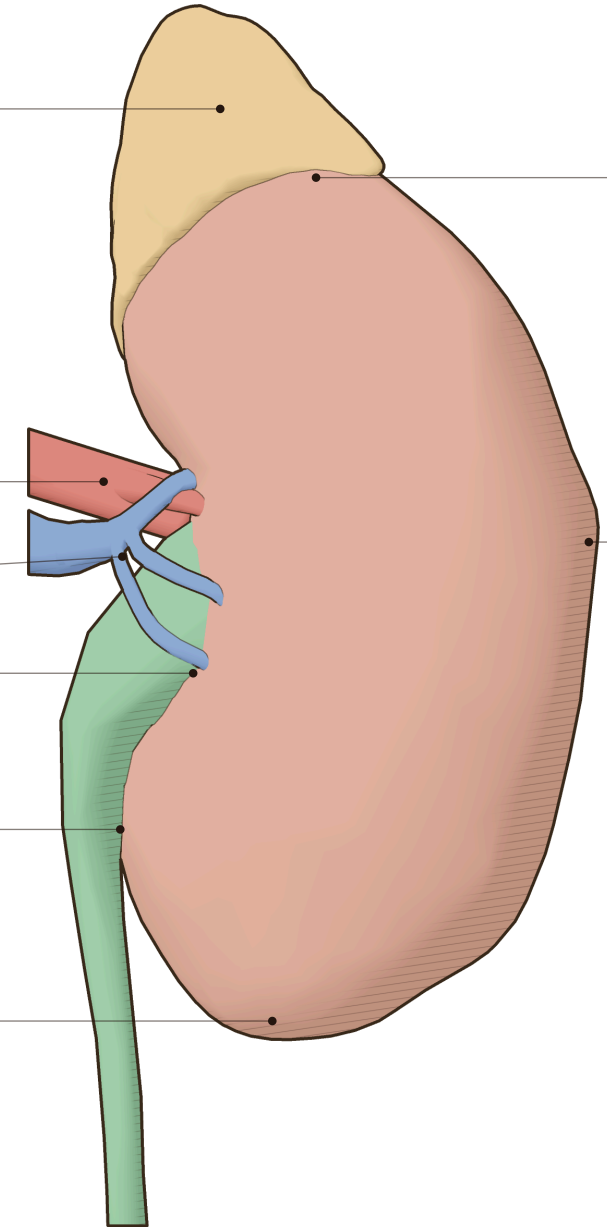
2 _____

3 _____

4 _____

5 _____

6 _____



RIGHT KIDNEY · POSTERIOR

7 _____

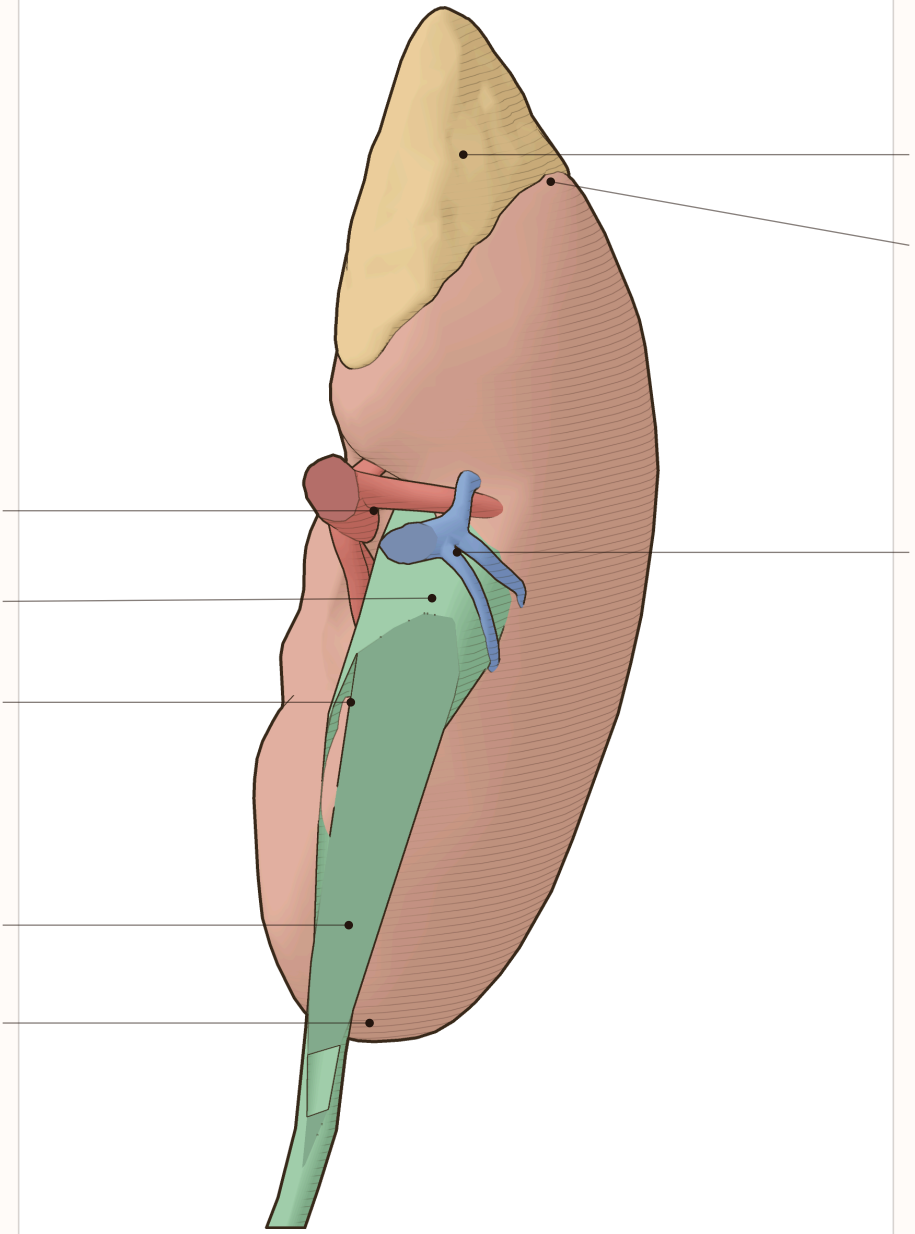
8 _____

NOTES · RELATIONS, BLOOD SUPPLY, CLINICAL

BLURT IT

RECALL CHECK ☐ Day 1 ☐ Day 3 ☐ Day 7 ☐ Day 21

ORGAN _____ VIEW _____ DATE _____



1 _____
2 _____
3 _____
4 _____
5 _____
6 _____
7 _____
8 _____

RIGHT KIDNEY · MEDIAL (HILUM)

NOTES · RELATIONS, BLOOD SUPPLY, CLINICAL

BLURT IT

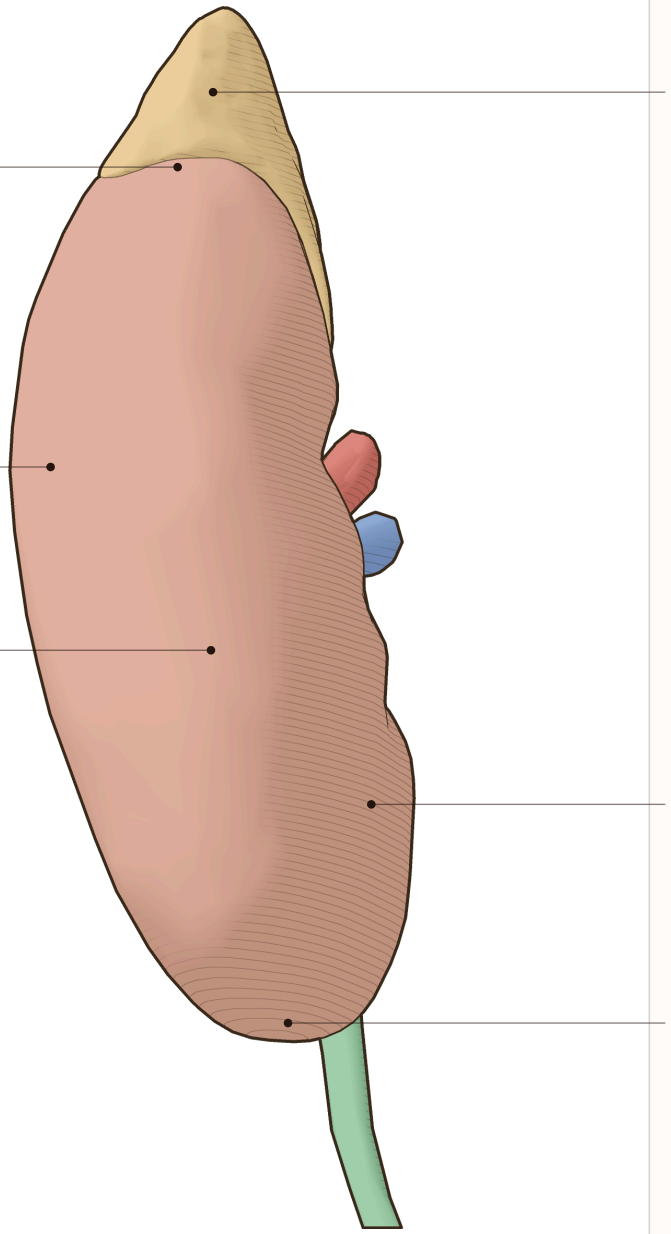
RECALL CHECK ☐ Day 1 ☐ Day 3 ☐ Day 7 ☐ Day 21

ORGAN _____ VIEW _____ DATE _____

1 _____

2 _____

3 _____



4 _____

5 _____

6 _____

RIGHT KIDNEY · LATERAL

NOTES · RELATIONS, BLOOD SUPPLY, CLINICAL

BLURT IT

RECALL CHECK ☐ Day 1 ☐ Day 3 ☐ Day 7 ☐ Day 21

ANSWER KEY · COVER IT, CHECK AFTER

RIGHT KIDNEY · ANTERIOR

1. Superior pole
2. Lateral border
3. Suprarenal (adrenal) gland
   Glandula suprarenalis
4. Renal artery
   Arteria renalis
5. Renal vein
   Vena renalis
6. Hilum
7. Ureter
   Ureter
8. Inferior pole

RIGHT KIDNEY · POSTERIOR

1. Suprarenal (adrenal) gland
   Glandula suprarenalis
2. Renal artery
   Arteria renalis
3. Renal vein
   Vena renalis
4. Hilum
5. Ureter
   Ureter
6. Inferior pole
7. Superior pole
8. Lateral border

RIGHT KIDNEY · MEDIAL (HILUM)

1. Renal artery
   Arteria renalis
2. Renal pelvis
3. Hilum
4. Ureter
   Ureter
5. Inferior pole
6. Suprarenal (adrenal) gland
   Glandula suprarenalis
7. Superior pole
8. Renal vein
   Vena renalis

RIGHT KIDNEY · LATERAL

1. Superior pole
2. Posterior surface
3. Lateral border
4. Suprarenal (adrenal) gland
   Glandula suprarenalis
5. Anterior surface
6. Inferior pole

TERMS OF USE

© School of MedTech. Free for your own study, on as many devices as you like.
Please don't re-share the files or sell them. Share the link instead:
medtech.walexlabs.com/templates, so everyone gets the latest version.

FIGURE CREDITS

Kidney, suprarenal gland, renal vessels, ureter: BodyParts3D, (c) The Database Center for Life Science, CC BY 4.0.
Names: Disseco study cards (WalexLabs), Latin per Terminologia Anatomica 2; English only where no card exists.
Figures are adapted (rendered as line art); CC BY parts stay under CC BY.